Measurement Results:

QRS 86 ms
QT/QTcB 368 / 427 ms
PR 190 ms
P 104 ms
RR/PP : 720 / 740 ms
P/QRS/T : 64/ -80/ 43 degrees



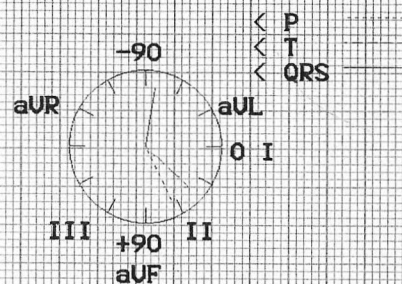

Interpretation:

Normal sinus rhythm
Left axis deviation
Inferior-posterior infarct , age undetermined
Abnormal ECG

Unconfirmed report.

